

KNEE TECHNIQUE GUIDE

Meniscal Root Repair Using a Two-Tunnel Technique

Robert F. LaPrade, MD, PhD

KNEE

HIP

SHOULDER

EXTREMITIES

Two-Tunnel Meniscal Root Repair Technique

The following technique guide was prepared under the guidance of Robert F. LaPrade, MD. Created under close collaboration with the surgeon, it contains a summary of medical techniques and opinions based upon his training and expertise in the field, along with his knowledge of Smith & Nephew's products. Smith & Nephew does not provide medical advice and recommends that surgeons exercise their own professional judgement when determining a patient's course of treatment. This guide is presented for educational purposes only. **Prior to performing this technique, or utilizing any product referenced herein, please conduct a thorough review of each product's indications, contraindications, warnings, precautions and instructions as detailed in the Instructions for Use provided with the individual components.**

As Described By

Robert F. LaPrade, MD, PhD

The Steadman Clinic, Vail, CO

THE STEADMAN CLINIC

Complex Knee & Sports

Medicine Surgeon

STEADMAN-PHILIPPON

RESEARCH INSTITUTE

Chief Medical Officer

Co-Director of the Sports

Medicine Fellowship Program

Director of the International

Research Scholar Program

Dr. LaPrade is a paid consultant
of Smith & Nephew

Overview

The meniscal roots are very important to overall joint health; however meniscal root tears are often underdiagnosed or misdiagnosed and, in my experience, represent from 10% to 21% of overall tears seen on MRI scans. It has been reported that a posterior horn medial meniscus root tear is equivalent to a subtotal medial meniscectomy,^{1,2} while a lateral meniscus root tear, where the menisiofemoral ligaments are also torn, likewise contributes to a meniscal deficient state.³

In patients with a meniscal root tear who have fairly normal articular cartilage of the ipsilateral compartment, Grade II chondromalacia or less, an attempt should be made for a meniscal root repair.⁴

In particular, meniscal root repairs can be especially beneficial to patients with fairly normal articular cartilage and who have evidence of *spontaneous osteonecrosis of the knee* (SONK) (medial femoral condyle).⁵

Biomechanical studies have validated that a meniscal root tear, or a radial root tear within 1cm of the meniscal root attachment, can be reattached to the tibia and can significantly restore joint contact area and joint forces.^{2,4} In addition, it has been reported that a meniscal root repair that is performed in a non-anatomic position, which usually means a medial meniscus root tear that is subluxed posteromedially, is equivalent to a subtotal meniscectomy.^{6,7} Therefore, all attempts should be made to try to release any adhesions causing meniscal root tears to be retracted in order to allow them to be located in the most anatomic position possible.⁸

There is no distinct upper age for a meniscal root repair. This should depend upon the patient's activity level, general overall health, associated comorbidities, joint alignment, and the degree of ipsilateral compartment chondromalacia. In patients who are otherwise active and who sustain a meniscal root tear, consideration should be made to performing a meniscal root repair.

Introduction

A meniscus root tear is defined as either an avulsion of the meniscal root from its attachment point or a radial root tear within 1cm of the root attachment. There are five types of meniscal root tears, with the most common being a Type 2 radial root tear.⁹

Most patients present with complaints of posterior knee pain, or of feeling a pop, when they are at maximal knee flexion. In traumatic cases, patients often have multi-ligament injuries or an ACL tear.^{10, 11} An MRI can be especially useful to determine the presence of a meniscus root tear because it can show detachment of the root on the axial cuts, extrusion on the coronal cuts, and a 'ghost sign' present on the sagittal images, which would indicate there is a lack of meniscal tissue due to the root tear and/or medial or lateral meniscal extrusion.^{4, 12} Concurrent with an MRI, the patient should have a standing AP view, a Rosenberg view to assess for joint line narrowing, and a long-leg alignment x-ray to assess for malalignment. Concurrent injuries often include a chondral lesion, which is most commonly found with a posterior horn root tear of the medial meniscus, or with an ACL tear, which most commonly affects the posterior horn lateral meniscus root attachment.¹¹

Indications and Contraindications for Meniscal Root Repairs

Meniscal root tear repairs should be considered in all patients who have a fairly normal activity level, knee ipsilateral compartment chondromalacia Grade II or less, and in those who may have a concurrent ligament reconstruction with evidence of extrusion of the meniscus. Contraindications would be patients who have advanced arthritis, grade 3 to 4 (which is not correctible with a cartilage repair procedure), severe malalignment, and in those with apparent extrusion of the root tear due to associated arthritis. In addition, all patients who have significant associated comorbidities that would preclude adequate healing or the ability to follow a focused postoperative rehabilitation program would not be good candidates for meniscal root repairs. Studies have demonstrated that patients have both improved clinical and radiographic outcomes with repairs compared to partial meniscectomies for root tears.^{13, 14, 15, 16} Overall, the transtibial repair technique has been validated as an effective method to restore the meniscal root.^{17, 18, 19}

Patient Positioning Prior to the Surgical Incisions

It is recommended that the patient's operative leg is placed into a leg holder positioned at the upper thigh, with the contralateral knee placed in an abduction stirrup to both remove it from the operative field and adequately pad the leg and peroneal nerve. This is particularly important for medial meniscal root repairs, which may require the use of a posteromedial arthroscopic portal. The foot of the operating table should be flexed to 90° to allow for positioning of the knee, with the table height adjusted as necessary based on the surgeon's preference. The patient should then be sterilely draped off and given prophylactic antibiotics prior to the surgical incisions (**Figure 1**).



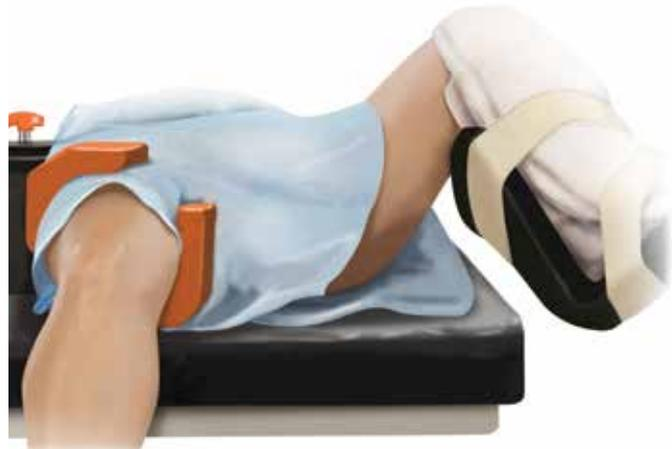

Figure 1: Right knee

Arthroscopic Portal Placement

Standard arthroscopic portals can be made anteriorly. Anterolateral and anteromedial portals can be made adjacent to the patellar tendon and at the normal positions, which allows surgeons to perform a standard arthroscopic evaluation of the knee. An accessory medial or lateral portal can also be placed, depending upon the position of the root tear, to allow for placement of an arthroscopic grasper or other instruments as necessary (**Figure 2**).



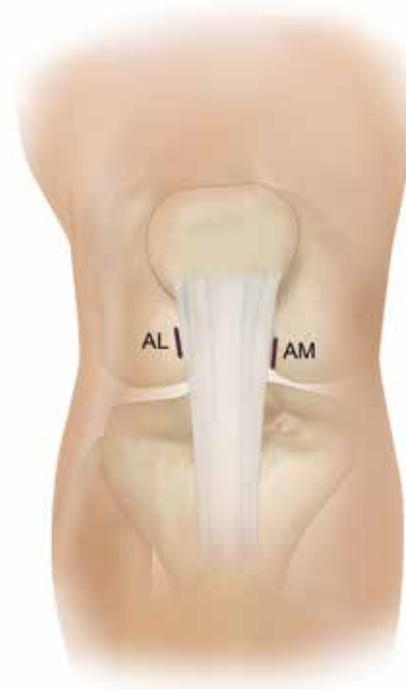

Figure 2: Right knee

Patients who have a tight medial compartment, limiting the placement of a suture passer from the anterior portals, may require the use of a posteromedial portal in order to pass a suture through the meniscal substance by accessing the root tear through the posteromedial aspect of the knee. This has been found to be the most common location for passing the root repair sutures when one is initially performing meniscal root repairs. Additionally, an arthroscopy needle may be used with a “pie-crusting” technique to complete a slight MCL release in tight joints.

Establishing the Anterolateral Portal

The anterolateral portal is established first and placed anterolaterally, just distal to the patellar tendon and patellar junction, to allow arthroscope positioning which minimizes placement through the retropatellar fat pad. This is performed with the use of a #11 blade. The blade should enter into the joint totally such that the arthroscopic instruments can be easily switched between the medial and lateral portals without difficulty.

Establishing an Anteromedial Portal

After the anterolateral portal is established, the arthroscopic camera should be inserted into the joint and the joint insufflated with normal saline. The arthroscope should then be positioned within the intercondylar notch. If there is an acute injury, some flushing out of the blood effusion may be necessary. The camera should then be positioned such that the 30° position is looking directly towards the anteromedial portal, and an arthroscopy needle should be used to localize the placement of this portal under direct vision. The portal should be placed just above the meniscal tissue and as close to the medial edge of the patellar tendon as possible. It is important not to place this portal too proximal or too medial because this can make it difficult to access the posteromedial aspect of the joint. A diagnostic arthroscopy can now be performed to assess the status of the suprapatellar pouch, patellofemoral joint, medial and lateral compartments, and to assess if any other intraarticular pathology needs to be treated.

Assessing for a Medial Meniscus Root Tear

The best way to access the posteromedial aspect of the medial meniscal posterior root attachment is to position the arthroscopic camera in the anterolateral portal and then to place the camera directly medial to the posterior cruciate ligament and then to view directly down on the meniscal root attachment (**Figure 3**). The surgeon can position the knee in an extended and valgus position in the leg holder, and then directly probe the meniscal attachment to confirm that a root tear is present. In many cases, the root tear is easily visible prior to placing the probe; however, the probe can help to assess the range of mobility in the meniscal root attachment, and to assess whether there is significant scarring that is retracting it into a nonanatomic posteromedial position.⁶ The medial meniscal root attachment is located approximately 1cm posterior to the apex of the medial tibial eminence⁸ (**Figure 4**). Radial root repairs should be positioned medially based upon how far medial the radial tear occurred from the root attachment.

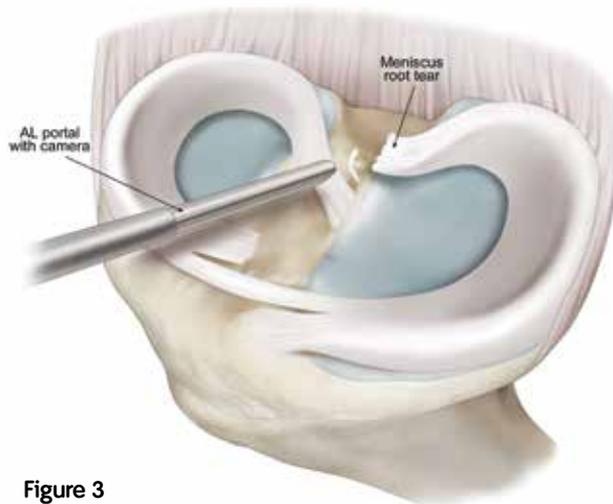

Figure 3



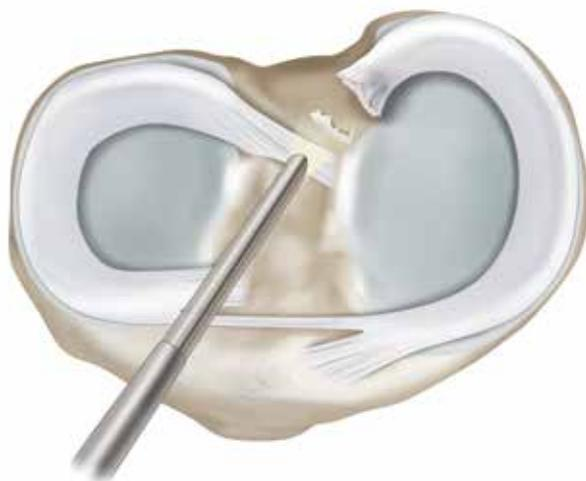

Figure 4

Preparation of Root Repair Bed on Tibia

Once the presence and reparability of the meniscal root tear is confirmed, and other significant pathology in the joint has been identified and treated as indicated, the next step is to prepare the bony bed for the meniscal root attachment on the posteromedial aspect of the tibia (**Figure 5**). A 4.5mm DYONICS® PLATINUM® Incisor Blade and 4.5mm DYONICS Curved Incisor Plus Elite Blade can be used to remove any scar tissue that may limit visualization.

A curette in the Meniscal Root Repair System can be used to decorticate the bony area on the posterolateral aspect of the medial tibial plateau where the meniscal root attachment is planned to be re-approximated (**Figure 6**). It is important to ensure that this area of decorticated bone extends to the posterior aspect of the tibia in order to maximize bony healing of the meniscal root repair.

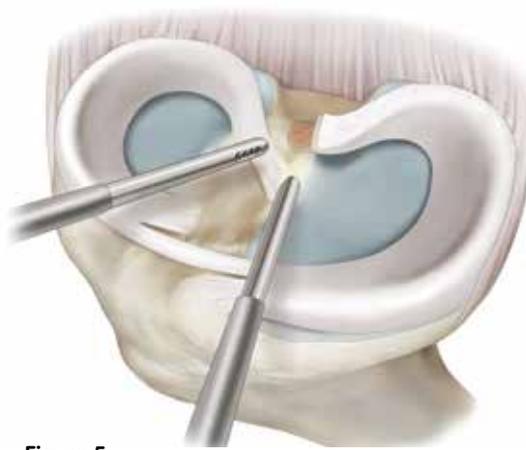

Figure 5

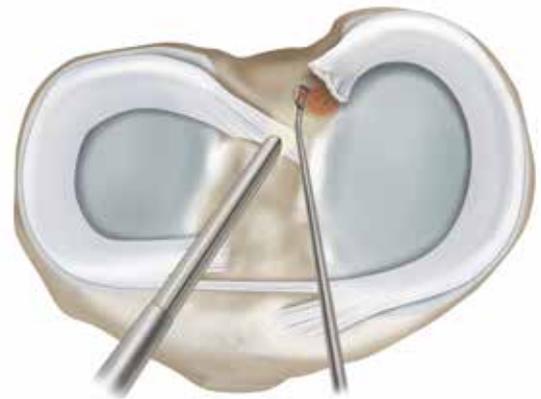

Figure 6

Preparation of the Meniscal Body

Except in very acute cases, most meniscal root repairs have to be released from scar tissue. The Rotary Scissors 20° right and Rotary Scissors 20° left can be very effective for releasing the scar tissue on both the inferior and superior surface of the meniscus. This can usually be accomplished by placing the camera in the anterolateral portal and accessing the meniscus from the anteromedial portal. In rare cases, a posteromedial portal may need to be placed in order to allow for the release of any scar tissue. During this step it is important to leave some capsule still attached to the meniscus to ensure that there is good meniscal substance present for the repair. The meniscus should be regularly grasped with a standard grasper to verify the level of mobility created by the release. Once it is determined that the meniscus is sufficiently released, the next step is to prepare the tunnels.



4.5mm *DYONICS®
INCISOR® Plus
PLATINUM Blade
72203013



4.5mm Curved
*DYONICS INCISOR®
Plus Elite Blade
72200494



ACUFEX®
Rotary Scissors
20° Hooked, Right
010815



ACUFEX®
Rotary Scissors
20° Hooked, Left
010814



MENISCAL ROOT
Repair System
7193J001

Two-tunnel Drill Preparation

The two-tunnel meniscal root repair technique utilizes two separate tunnels, placed approximately 5mm apart in order to best ensure meniscal tissue apposition against the decorticated tibia.²⁰

The Smith & Nephew Curved Aimer Guide is used to drill the first tunnel with a 2.8mm two-piece drill set, this will be the posterior tunnel for the repair.

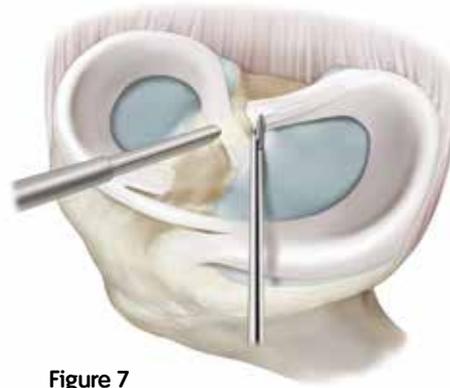

Figure 7

Using the grasper to place the meniscus at the desired position, the surgeon can verify that there is no significant tension on the meniscus at this location, and then the drill guide tip can be positioned at this location (**Figure 7**).

The guide pin and sheath are then reamed and the position verified (**Figure 8**). Ideally, the sheath tip should be placed so that it is level with the tibial surface. It is best to have the sheath right at the level of the decorticated bone because the monofilament loop can be cut when it is pulled down the sheath when the sheath is protruding into the joint. Any bony or soft tissue debris around the sheath tip can be cleaned off with the shaver at this time.



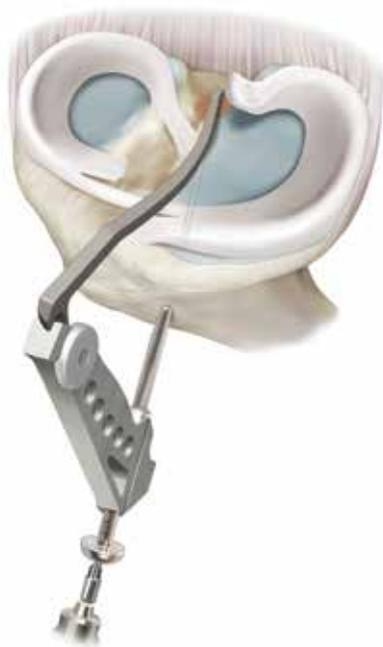

Figure 8



Curved Aimer Guide, Left
71935074



Curved Aimer Guide, Right
71935075



ACUFEX[®] DIRECTOR MRR
Drill Guide Handle
71935073



ACUFEX DIRECTOR MRR
Angled Bullet
71935072

The Offset Guide Device is then used to pass the second sheath and drill. The Offset Guide has offsets of between 5-7mm to allow it to be positioned in a manner that allows for the ideal placement of the second tunnel. Once the tunnel is drilled and it is in the desired location, the drill can be removed and the sheath position can be assessed (**Figure 9**). Once both sheaths are placed, attention can be turned to passing sutures through the meniscus tear (**Figure 10**).



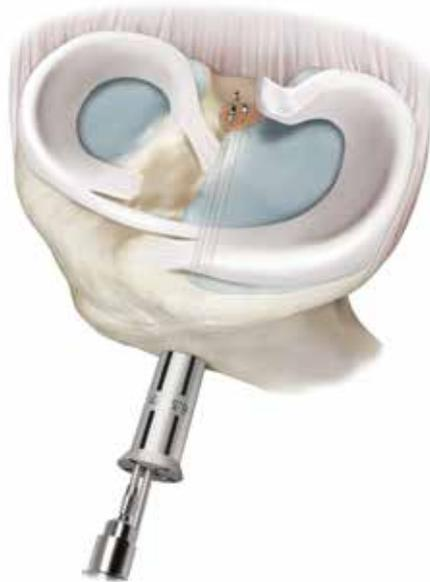

Figure 9

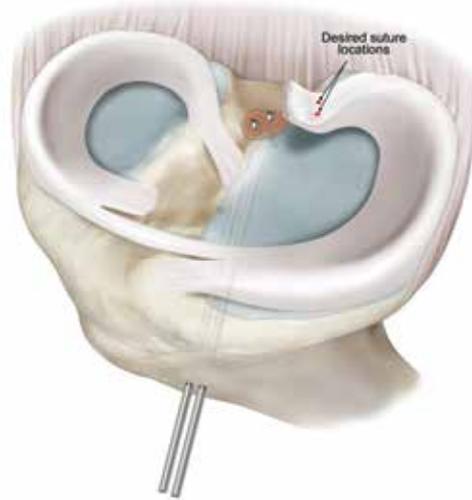

Figure 10

Passing the First Suture

The FIRSTPASS[®] MINI Suture Passer is used to pass the sutures through the posterior horn of the meniscus. The FIRSTPASS MINI Suture Passer may be used to pass either #2 Suture or ULTRATAPE Suture. The FIRSTPASS MINI Suture Passer is best positioned through the anteromedial portal which is adjacent to the medial edge of the patellar tendon. The sutures should be passed through good substance and good tissue in the posterior horn of the meniscus, as far posterior as possible and leaving about a 3mm to 4mm lateral tissue bridge posteriorly. In general, the device is placed 4-5mm medial to the edge of the meniscus to ensure there is sufficient tissue to hold the sutures (**Figure 11**).

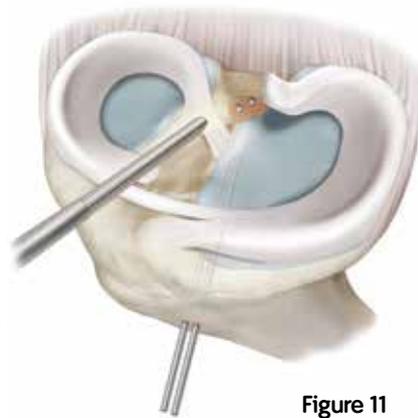

Figure 11



MENISCAL ROOT
Repair Offset Guide
71935076



FIRSTPASS MINI
Suture Passer
72290128



MENISCAL ROOT
Repair Pack with
ULTRATAPE Suture
71935068



MENISCAL ROOT
Repair Pack with
ULTRABRAID[®] Suture
71935070

Note: When entering the joint space, the device may be turned 90° to help avoid disruption to articular cartilage (**Figure 12**). After grasping the meniscus (**Figure 13**), turn the device approximately 45° prior to deploying suture to help minimize disruption to the articular cartilage when deploying the needle (**Figure 14**).

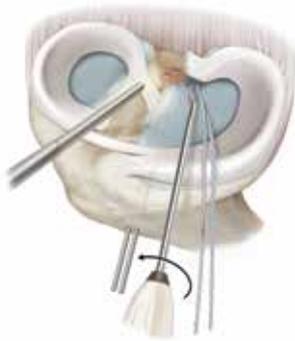

Figure 12



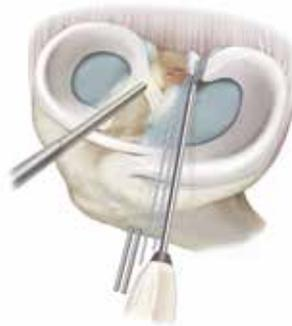

Figure 13

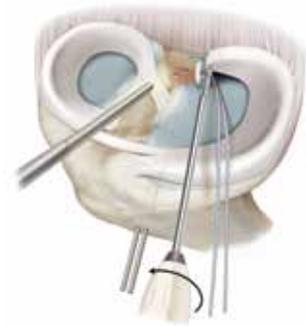

Figure 14

It is very important to ensure that the sutures that are passed into the meniscus do not have a soft tissue bridge in the retropatellar fat pad because this could result in the meniscal sutures pulling out of the meniscus when the sutures are passed down the tibia. Therefore, a ring grasper is used to pull the sutures out over a CLEAR-TRAC® 5.5x72mm Threaded Cannula located in either the anteromedial or anterolateral arthroscopic portal. Once it is verified there is no soft tissue bridge, a monofilament passing suture is passed up the more posterior sheath, which is then concurrently pulled out through the cannula that has the sutures in the meniscus (**Figure 15**). The suture ends are then passed through the monofilament loop to allow it to be shuttled down the tibial tunnel. Prior to pulling the monofilament loop down the tibia, the sheath should be removed from the tibia with small pliers to ensure that the loop is not cut by the end of the sheath when the sutures are passed. Once the sheath has been removed with the pliers, the monofilament passing suture can then be used to slowly pull the sutures down through the posterior tunnel. A probe should then be used to ensure that the sutures are in the desired location around the meniscus substance. Once this step is completed, the second suture can be passed.

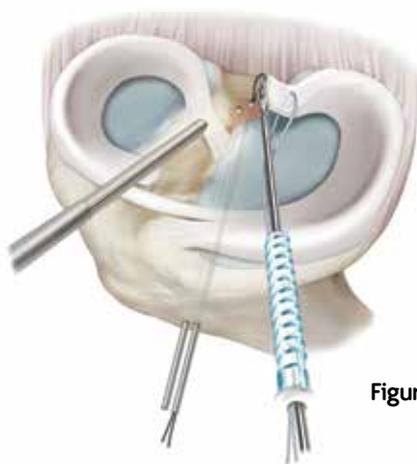

Figure 15



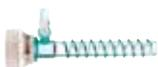

CLEAR-TRAC®
5.5x72mm
Threaded Cannula
72200907

Passing the Second Suture

In a similar fashion to passing the first suture, the FIRSTPASS[®] MINI Suture Passer passing device is utilized to pass the suture through the substance of the posterior horn of the meniscus, in an anterior position compared to the previous suture. This suture is then passed out anteriorly through the cannula. After verification that there are no soft tissue bridges through the arthroscopic portal, a monofilament loop is passed up the second sheath (**Figure 16**). The loop is then pulled out the passing cannula and the metal sheath in the tibia is removed with pliers. The second suture can then be shuttled down the tibia. One should probe the sutures and ensure that they are circumferentially around the desired location of the meniscus root tear. The meniscus can then be probed and the knee can be flexed and extended to verify that the meniscus tissue has been sufficiently released and not tethered to posterior scar tissue, such that an early range of motion protocol can be performed.

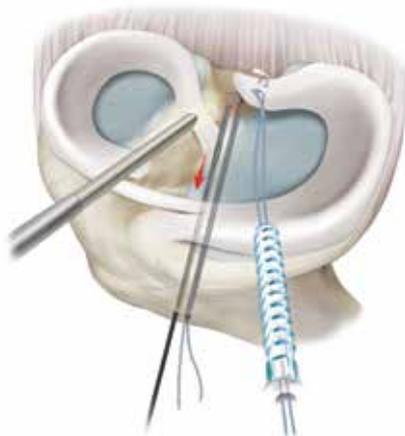

Figure 16



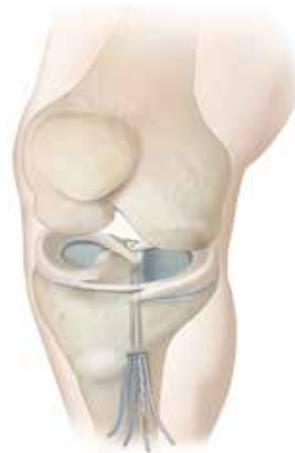

Figure 17

The root repair sutures can then be tied over an ENDOBUTTON[®] Fixation Device, over the anterior tibial cortex (**Figure 17**). The sutures in the posterior root should be tied first (over the holes on one side of the endobutton) followed by securing the root repair sutures in the anterior aspect of the root repair. Two ends of a single suture are tied together.

Use of an Anteromedial Arthroscopic Portal

In some circumstances it can be difficult to access the posterior horn medial meniscus anteriorly with the passing suture device. In those circumstances, a small anteromedial accessory portal can be made. An arthroscopy needle is used to localize this portal, and a small poke hole is made through the skin and joint capsule, through which a grasper is placed. The grasper can then be used to position the meniscus substance into the desired location of the FIRSTPASS MINI Suture Passer device.

How to Deal with a Tight Medial Compartment

In some instances, it may be difficult to pass the devices into the medial compartment due to some tightness. In those circumstances, an arthroscopy needle can be used to gently place 7-10 poke holes in the meniscomfemoral portion of the superficial medial collateral ligament, close to its femoral attachment site, to allow for an increased amount of medial compartment gapping. Medial compartment gapping of about 1mm to 1.5mm is usually sufficient to allow for adequate access from the anterior portals.

Posterior Portal Access for Medial Root Tears

In some circumstances, it may not be possible to repair the meniscus root from the anterior portals. When this occurs, a posteromedial portal can be made and an ACCU-PASS[®] Suture Shuttle crescent device can be placed through the posterior horn of the meniscus and a monofilament shuttled through the meniscus and then pulled out an anterior portal. A suture can then be placed into the monofilament when the device is removed posteromedially. The sutures can also be shuttled out anteriorly, through an arthroscopic cannula, to ensure there is no soft tissue bridge. The sutures are then individually shuttled down the tibial tunnels, and this step repeated when necessary.

Posterolateral Meniscal Root Tears

In the majority of cases, a posterior horn lateral meniscus root tear is associated with an ACL tear.¹¹ In those circumstances, the root tear can be arthroscopically visualized from the anterolateral arthroscopic portal, and most of the work performed from the anteromedial portal. The 4.5mm DYONICS[®] Curved Incisor Plus Elite Shaver is ideal for preparing the root repair location. It is important to recognize that the lateral meniscal root attachment is only about 12mm posterior to the posterior aspect of the anterior root attachment, and 4-5mm posterior to the apex of the lateral tibial eminence.⁸ Therefore, this is much more easily accessed than the posterior horn medial meniscus root when an ACL is torn. Performing the lateral root repair prior to placing the ACL graft is recommended in order to access this root and easily reposition it; only after drilling the tibial tunnel for the ACL to avoid potentially drilling through the root repair sutures and disrupting the repair. In most circumstances, the meniscal tissue can be accessed directly from the two anterior portals, although a small accessory lateral portal can be made after localization with an arthroscopy needle and using a grasper to deliver the meniscal tissue into a meniscal passing device, if necessary.



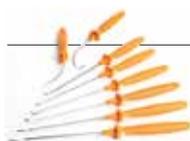

ACCU-PASS[®]
Suture Shuttle
7210426



4.5mm DYONICS[®]
INCISOR[®] Plus
PLATINUM Blade
72203013



4.5mm Curved
DYONICS INCISOR[®]
Plus Elite Blade
72200494

Postoperative Rehabilitation[†]

Meniscal root tears have been found biomechanically to have significant stress on them when the knee is maximally flexed, especially past 90° (**Figure 18**). Therefore, meniscal root sutures should be tied with the knee flexed to 90° to ensure that motion can be performed to at least 90° initially. The rehabilitation protocol requires that the patient is non-weight bearing for six weeks, with knee flexion limited from 0° to 90° for the first two weeks. After two weeks, flexion is increased as tolerated. After the six-week postoperative time frame, patients may slowly initiate a partial protective weight bearing program and wean off of crutches when they can ambulate without a limp.



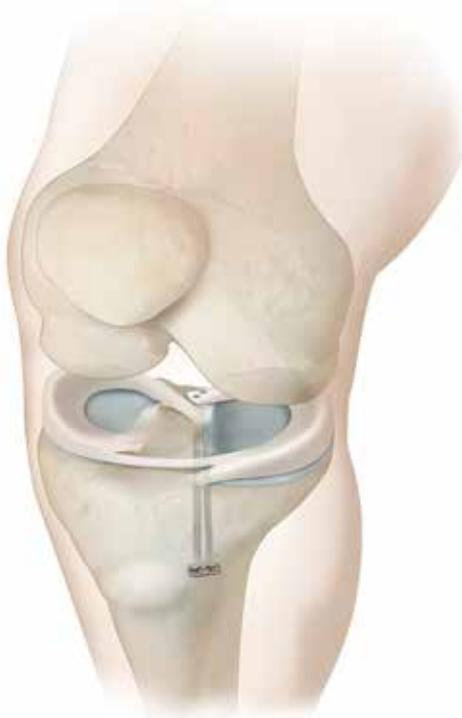

Figure 18

In patients with ipsilateral compartment malalignment, who did not also have a concurrent osteotomy, consideration may be given to an unloader brace for four months postoperatively. Leg presses past 70° during the first four months postoperatively should be avoided, as should cross-legged sitting, deep squats and squatting and lifting, due to the significant stress that is placed on the posterior horn of the meniscus repair with these maneuvers. In general, it takes five to seven months for the meniscus root repair to be sufficiently healed and for patients to resume impact activities (if these are indicated based on other associated pathology and the patient's desired activity level).

† The views and opinions expressed for postoperative care are solely those of the surgeon(s) and do not reflect the views of Smith & Nephew. In no event shall Smith & Nephew be liable for any damages whatsoever (including, without limitation, damages for loss of business profits, business interruption, loss of business information, or other pecuniary loss) arising out of the use of or inability to use the expressed views.

Pearls to Avoid Technical Difficulties:

- Engage the pin collar into the sheath prior to reaming
- Put the knee through a range of motion prior to tying the root repair sutures and with traction on the sutures to ensure the root repair does not have too much tension on it, and to verify that an adequate release of scar tissue was performed
- Pull the tibial metal sheath out prior to pulling the monofilament loop down the tibia
- Release enough scar to allow for the root tear to be positioned correctly

Curved Aimer Guide Alignment

	Medial Meniscus	Lateral Meniscus
Right Knee	Curved Aimer Guide, Left	Curved Aimer Guide, Right
Left Knee	Curved Aimer Guide, Right	Curved Aimer Guide, Left

Special Considerations for Meniscal Root Repairs

- Patients with significant varus alignment, with a posteromedial root tear, and minimal chondromalacia of the ipsilateral compartment should consider a concurrent proximal tibial osteotomy (PTO)
- When there are posterior horn medial meniscus root tears associated with a PCL tear and a planned PCL reconstruction, place both the PCL and root repair guide pins and verify position with fluoroscopy prior to reaming either of the pins²¹
- When there are bilateral root tears, ensure the sheaths do not converge
- For a concurrent ACL reconstruction and a meniscal root tear, place the root repair tunnels and suture prior to reaming the ACL tibial tunnel; tie the sutures after securing the ACL graft in the femoral tunnel

References

1. Allaire R, Muriuki M, Gilbertson L, et al. Biomechanical consequences of a tear of the posterior root of the medial meniscus. Similar to total meniscectomy. *J Bone Joint Surg Am* 2008; 90: 1922-31.
2. Padalecki JR, Jansson KS, Smith SD, et al. Biomechanical consequences of a complete radial tear adjacent to the medial meniscus posterior root attachment site: in situ pull-out repair restores derangement of joint mechanics. *Am J Sports Med* 2014; 42: 699-707.
3. LaPrade CM, Jansson KS, Dornan G, et al. Altered tibiofemoral contact mechanics due to lateral meniscus posterior horn root avulsions and radial tears can be restored with in situ pull-out suture repairs. *J Bone Joint Surg Am* 2014; 96: 471-9.
4. Bhatia S, LaPrade CM, Ellman MB, et al. Meniscal root tears: significance, diagnosis, and treatment. *The American journal of sports medicine* 2014; 42: 3016-30.
5. Robertson DD, Armfield DR, Towers JD, et al. Meniscal root injury and spontaneous osteonecrosis of the knee: an observation. *J Bone Joint Surg Br* 2009; 91: 190-5.
6. LaPrade CM, Foad A, Smith SD, et al. Biomechanical consequences of a nonanatomic posterior medial meniscal root repair. *Am J Sports Med* 2015; 43: 912-20.
7. Starke C, Kopf S, Grobel KH, et al. The effect of a nonanatomic repair of the meniscal horn attachment on meniscal tension: a biomechanical study. *Arthroscopy* 2010; 26: 358-65.
8. Johannsen AM, Civitarese DM, Padalecki JR, et al. Qualitative and quantitative anatomic analysis of the posterior root attachments of the medial and lateral menisci. *Am J Sports Med* 2012; 40: 2342-7.
9. LaPrade CM, James EW, Cram TR, et al. Meniscal root tears: a classification system based on tear morphology. *Am J Sports Med* 2015; 43: 363-9.
10. Feucht MJ, Bigdon S, Mehl J, et al. Risk factors for posterior lateral meniscus root tears in anterior cruciate ligament injuries. *Knee Surg Sports Traumatol Arthrosc* 2015; 23: 140-5.
11. Matheny LM, Ockuly AC, Steadman JR, et al. Posterior meniscus root tears: associated pathologies to assist as diagnostic tools. *Knee Surg Sports Traumatol Arthrosc: official journal of the ESSKA* 2015; 23: 3127-31.
12. Choi SH, Bae S, Ji SK, et al. The MRI findings of meniscal root tear of the medial meniscus: emphasis on coronal, sagittal and axial images. *Knee Surg Sports Traumatol Arthrosc* 2012; 20: 2098-103.
13. Chung KS, Ha JK, Yeom CH, et al. Comparison of Clinical and Radiologic Results Between Partial Meniscectomy and Refixation of Medial Meniscus Posterior Root Tears: A Minimum 5-Year Follow-up. *Arthroscopy* 2015; 31: 1941-50.
14. Chung KS, Ha JK, Ra HJ, et al. A meta-analysis of clinical and radiographic outcomes of posterior horn medial meniscus root repairs. *Knee Surg Sports Traumatol Arthrosc* 2016; 24: 1455-68.
15. Feucht MJ, Kuhle J, Bode G, et al. Arthroscopic transtibial pullout repair for posterior medial meniscus root tears: a systematic review of clinical, radiographic, and second-look arthroscopic results. *Arthroscopy* 2015; 31: 1808-16.
16. Han SB, Shetty GM, Lee DH, et al. Unfavorable results of partial meniscectomy for complete posterior medial meniscus root tear with early osteoarthritis: a 5- to 8-year follow-up study. *Arthroscopy* 2010; 26: 1326-32.
17. Ellman MB, LaPrade CM, Smith SD, et al. Structural Properties of the Meniscal Roots. *Am J Sports Med* 2014; 42: 1881-7.
18. Kopf S, Colvin AC, Muriuki M, et al. Meniscal root suturing techniques: implications for root fixation. *Am J Sports Med* 2011; 39: 2141-6.
19. LaPrade RF, LaPrade CM, James EW. Recent advances in posterior meniscal root repair techniques. *J Am Acad Orthop Surg*. 2015 Feb;23(2):71-6.
20. LaPrade CM, LaPrade MD, Turnbull TL, et al. Biomechanical evaluation of the transtibial pull-out technique for posterior medial meniscal root repairs using 1 and 2 transtibial bone tunnels. *Am J Sports Med*. 2015 Apr;43(4):899-904.
21. LaPrade CM, Smith SD, Rasmussen MT, et al. Consequences of tibial tunnel reaming on the meniscal roots during cruciate ligament reconstruction in a cadaveric model, Part 2: The posterior cruciate ligament. *Am J Sports Med* 2015; 43: 207-12.

Ordering Information

To order the items used in this technique, call +1 800 821 5700 in the US or contact an authorized Smith & Nephew representative.

Prior to performing this technique or utilizing any product referenced herein, please conduct a thorough review of each product's indications, contraindications, warnings, precautions and instructions as detailed in the Instructions for Use provided with the individual components.

MENISCAL ROOT Repair System

Reference #	Description
72290128	FIRSTPASS® MINI Suture Passer
7193J001	MENISCAL ROOT Repair System
System includes:	
71935072	ACUFEX® DIRECTOR MRR Angled Bullet
71935073	ACUFEX DIRECTOR MRR Drill Guide Handle
71935071	Open Curette S
71935076	MENISCAL ROOT Repair Offset Guide
71935074	Aimer Guide Curve – Left
71935075	Aimer Guide Curve – Right
Disposable Kits:	
71935070	MENISCAL ROOT Repair Pack with ULTRABRAID® Suture
71935068	MENISCAL ROOT Repair Pack with ULTRATAPE Suture
71935360	MENISCAL ROOT Repair Instruments Pack

Indications for Use

The FIRSTPASS MINI Suture Passer is intended for medical purposes to manipulate tissue in orthopedic surgery.

Smith & Nephew DYONICS® Disposable Endoscopic Blades are indicated for resection of soft and osseous tissues in both large and small articular cavities.

Supporting healthcare professionals for over 150 years

The FIRSTPASS MINI Suture Passer is manufactured by ArthroCare Corporation
7000 West William Cannon Drive, Austin, TX 78735.